

Introduction to Auscultation Curriculum



Table of Contents

Table of Contents 3

Curriculum Structure..... 4

Lesson Structure..... 5

Lesson One – Introduction to Auscultation..... 6

 FOCUS: Part One – Anatomy Pre-Quiz 7

 FOCUS: Part Two – Empathy Activity..... 10

 LEARN: Auscultation Slide Presentation 13

 REVIEW: Auscultation Activity..... 15

Sources 22

Name: _____ Class: _____

Anatomy Pre-Quiz

Number the diagrams below with the correct anatomical landmark term.

1. Left Lower Quadrant
2. Umbilicus
3. Anterior Axillary Line
4. Right Upper Quadrant
5. Right Upper Lobe
6. Intercostal Space
7. Left Upper Lobe
8. Right Lower Quadrant
9. Sternal Border
10. Right Middle Lobe
11. Left Upper Quadrant
12. Midclavicular Line
13. Right Lower Lobe
14. Left Lower Lobe



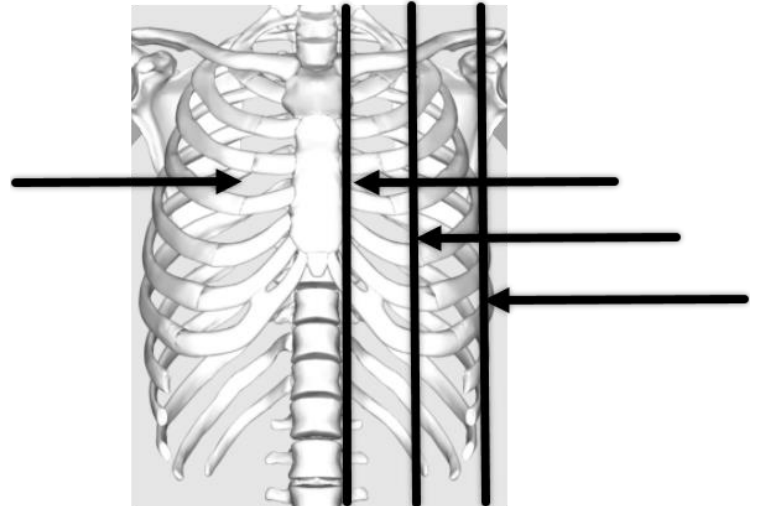

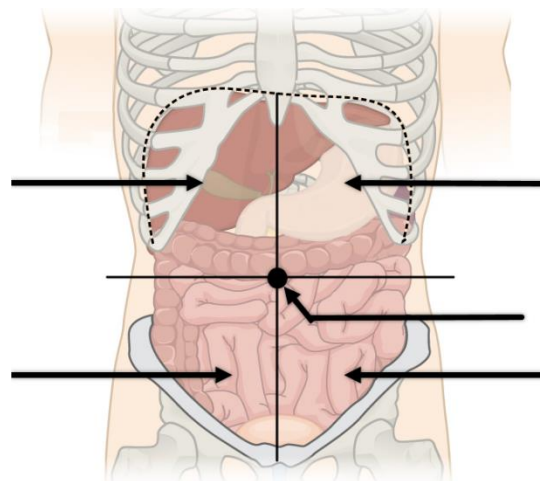

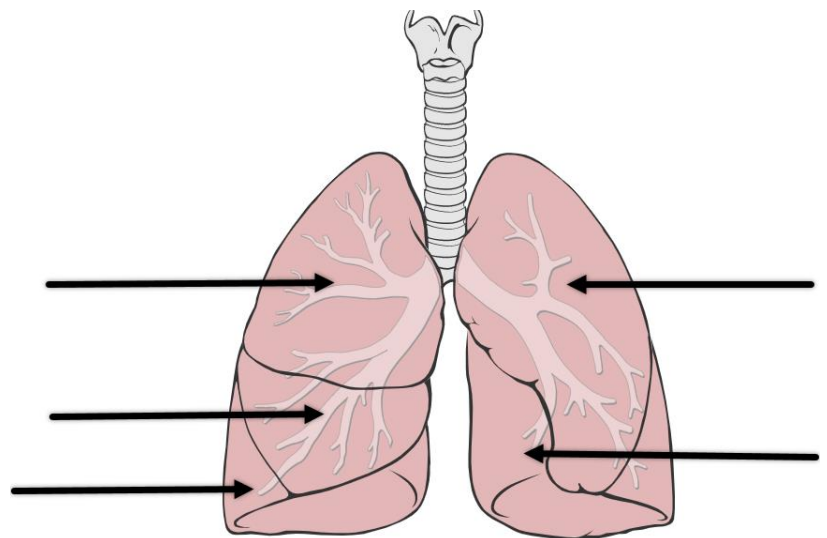

Modified from Anatomography (2013). File:Triceps_brachii_muscle10 [Illustration]. *Wikimedia Commons*.
https://commons.wikimedia.org/wiki/File:Triceps_brachii_muscle10.png

Modified from Jmarchn (2015). File:Abdominal_Quadrant_Regions_Cleaned [Illustration]. *Wikimedia Commons*.
https://commons.wikimedia.org/wiki/File:Abdominal_Quadrant_Regions_Cleaned.png

Modified from Lynch, P. (2006 File:Lungs_diagram_simple [Illustration]. *Wikimedia Commons*.
https://commons.wikimedia.org/wiki/File:Lungs_diagram_simple.svg